

Figure 1

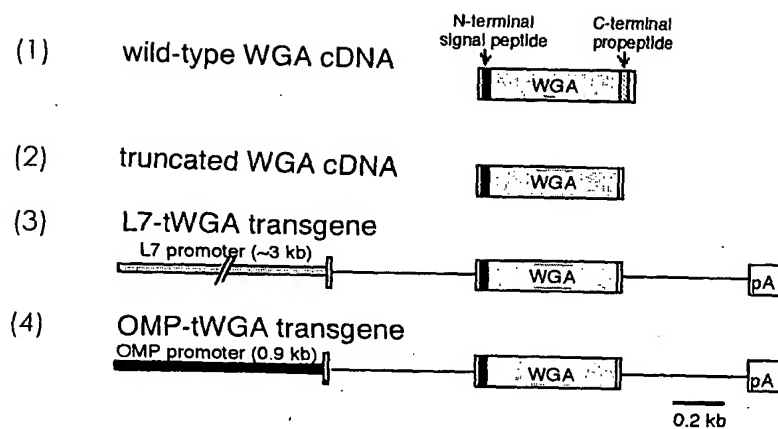

Figure 2



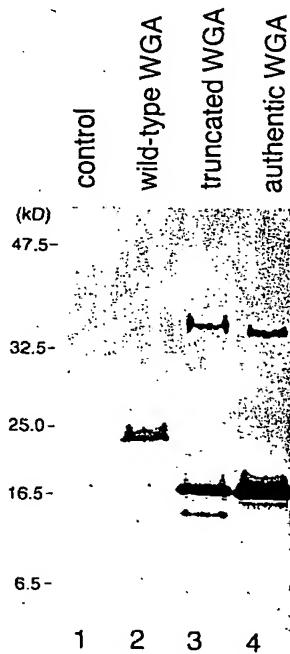

BEST AVAILABLE COPY

Figure 3

Figure 4

BEST AVAILABLE COPY



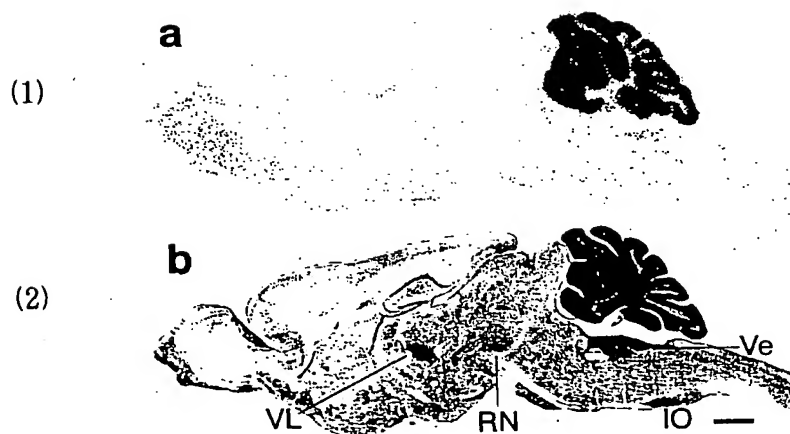

VL : thalamic ventrolateral nucleus

Ve : vestibular nucleus

RN : red nucleus

IO : inferior olivary nucleus

Figure 5

Figure 6



BEST AVAILABLE COPY

Figure 7



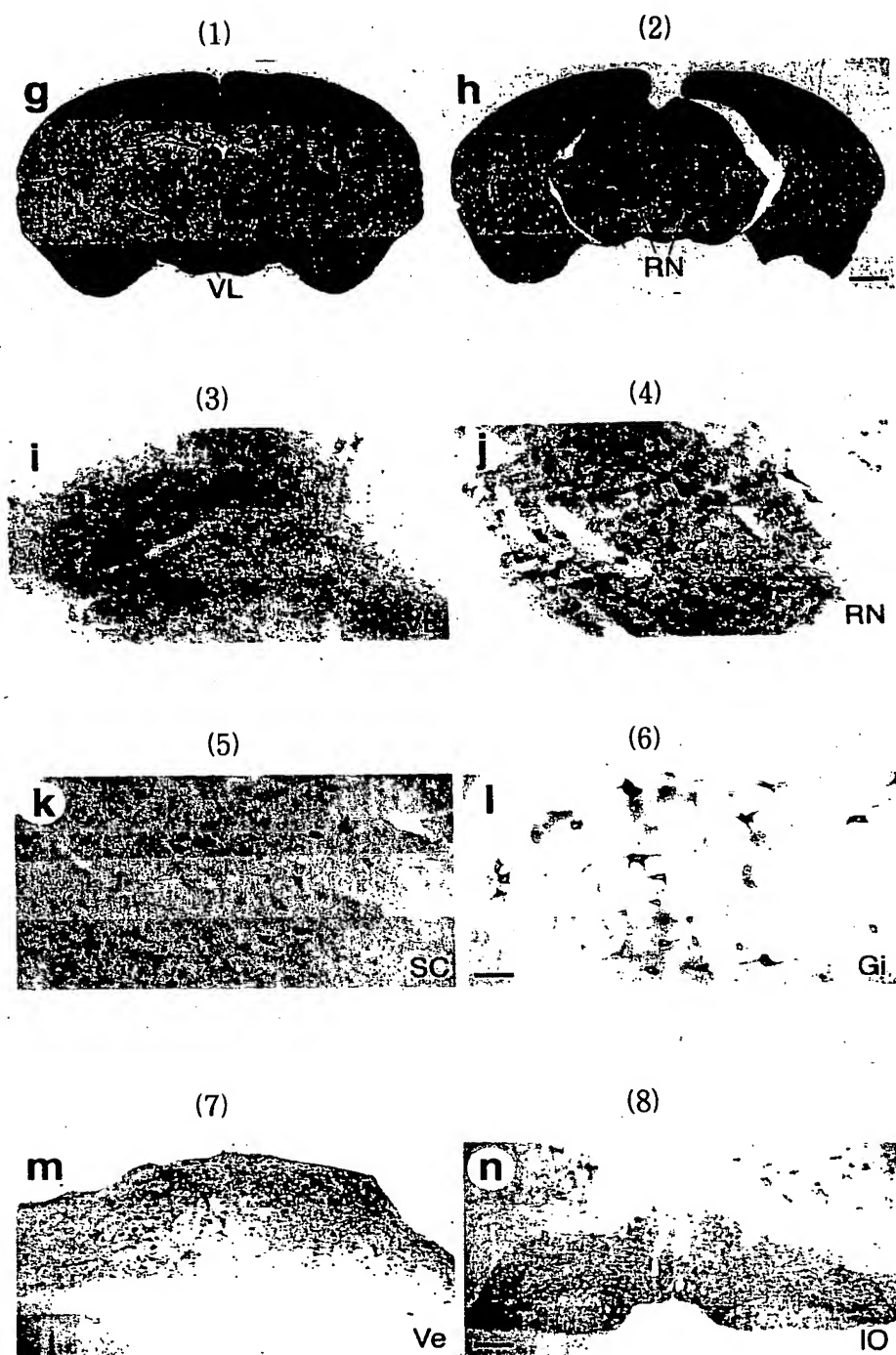

VL : thalamic ventrolateral nucleus

Ve : vestibular nucleus

RN : red nucleus

SC : superior colliculus

Gi : gigant cellular reticular nucleus

IO : inferior olivary nucleus

Figure 8



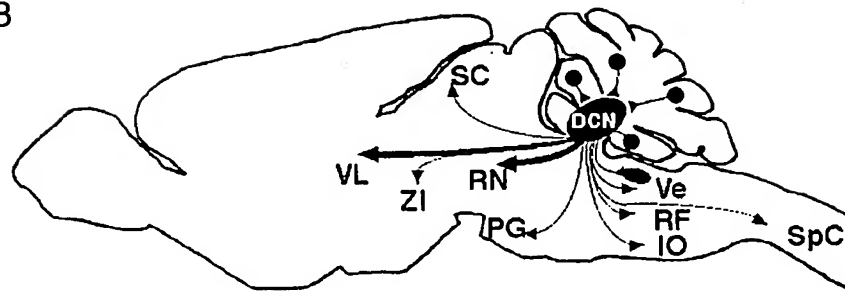

DCN : deep cerebellar nuclei

SC : superior colliculus

VL : thalamic ventrolateral nucleus

ZI : zona incerta

RN : red nucleus

Ve : vestibular nucleus

PG : pontine nuclei

RF : brain stem reticular formation

IO : inferior olivary nucleus

SpC : spinal cord

Figure 9

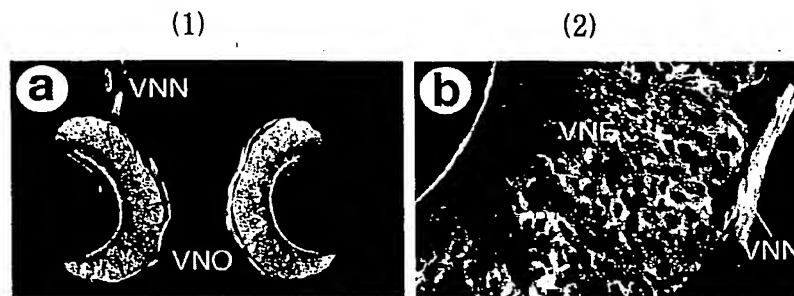

VNN : vomeronasal nerve bundle

VNO : vomeronasal organ

VNE : vomeronasal epithelium

Figure 10

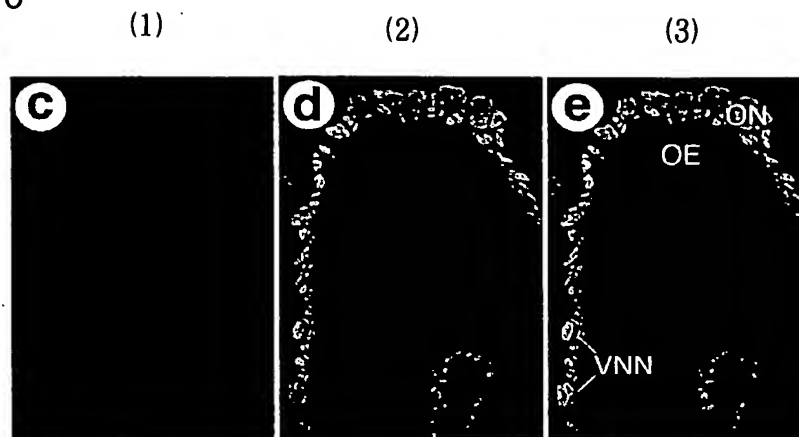

ON : olfactory nerves

OE : olfactory epithelium

VNN : vomeronasal nerve bundle

Figure 11



AOB : accessory olfactory bulb

BEST AVAILABLE COPY

Figure 12

Figure 13



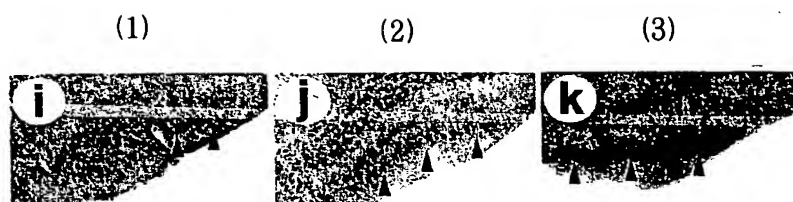

BEST AVAILABLE COPY

Figure 14



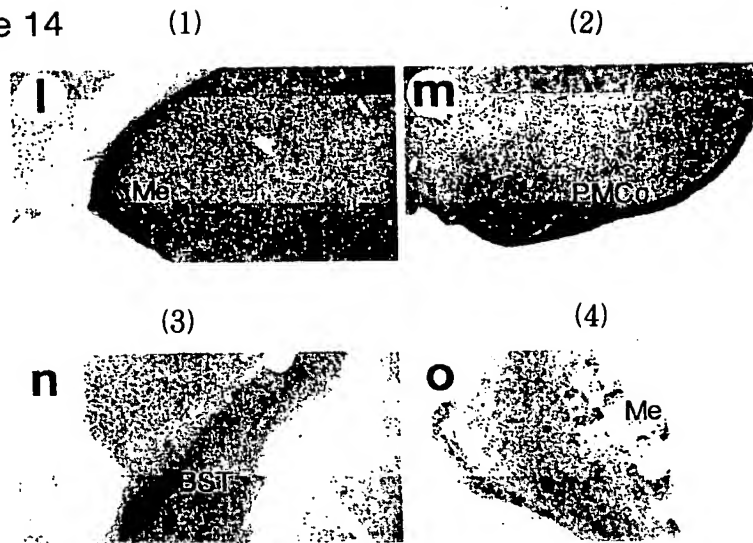

Me : medial amygdaloid nucleus

PMCo : posteromedial cortical amygdaloid nucleus

BST : bed nucleus of stria terminalis

BEST AVAILABLE COPY

Figure 15



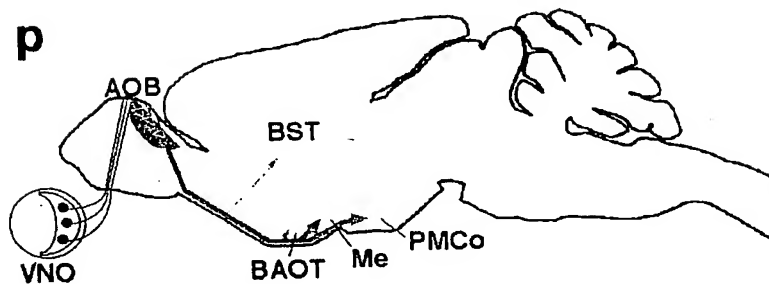

AOB : accessory olfactory bulb

BST : bed nucleus of stria terminalis

VNO : vomeronasal organ

BAOT : bed nucleus of accessory olfactory pathway

Me : medial amygdaloid nucleus

PMCo : posteromedial cortical amygdaloid nucleus